

Photizo[®] Case study Eye Trauma

- Patient:** The patient was presented with a very painful and swollen eye caused by bite wounds from another dog. Due to the extensive intraocular bleeding and swelling, the owner was warned of possible enucleation.
- Treatment:** Phototherapy was done once a day, for 3 minutes. The patient was kept on concurrent antibiotics and systemic anti-inflammatory drugs.
- Outcome:** After only 5 phototherapy sessions, the swelling, bleeding and pain had subsided completely and the patient was sent home.



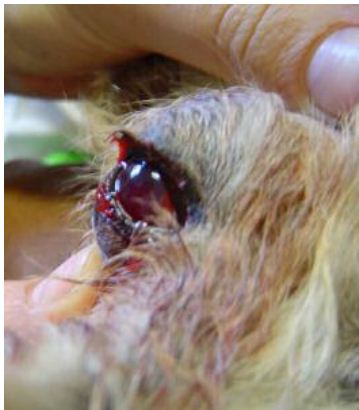

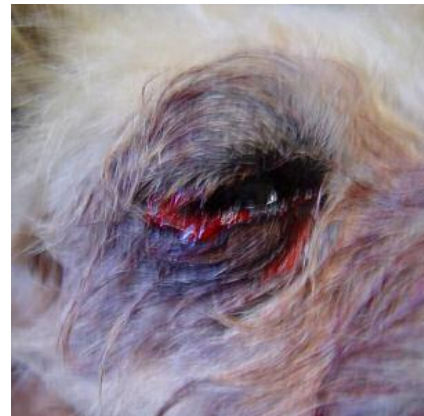

Presenting Eye – Before Photizo Treatment



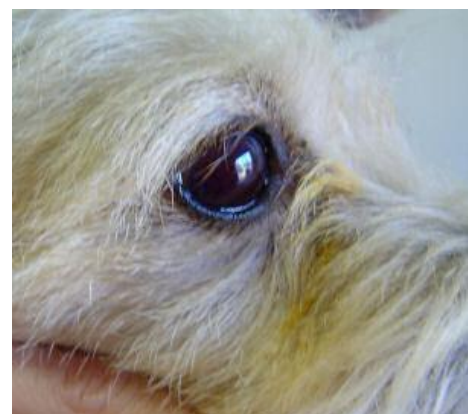

4 days later after 3 photizo treatment sessions